

Eye Trauma: Incidence

- 1.3 million eye injuries in the US per year.
- 40,000 of these injuries lead to blindness in the US.

Ophthalmic Emergencies

	Minutes Count	Hours Count	Less Urgent
Trauma	Chemical burn Compartment syndrome (retrobutoar hemorihage)	Ruptured globe Cranial penetration	Comeal abrasion Foreign body; Comea, out, gobe Blunt closed eye injuries Hiphama, Travmatir risk Sphinder lead, Angle recession Vareous here, Choroidal probre Rebrald declarent Optic neuropathy Orbital tractures Lid lacerations
(Non traumatic) Ocular / Systemic Disorders*	Angle closure CRAO	Orbital cellulitis Corneal ulcer	Conjunctivitis Non traumatic Iritis Retinal detachments Vitreous hemorrhage

History

- · Are one or both eyes affected?
- · Vision ? Vision prior to trauma ?
- · Other symptoms?
- · Duration of symptoms?
- · Any surgery prior to trauma?
- Circumstances surrounding the injury e.g. work related, MVA etc.

Evaluation

- Vision
- · Inspection:
 - External exam (adnexae, globe)
 - Motility
- Anterior segment (globe)
- Pupils (APD)
- · Fundus, Intraocular Pressure,
- · Confrontation VF
- · Role of imaging in the evaluation

Examining the eye with a swollen lid

Imaging of Orbital Trauma



CT scan is preferable to MRI

- Bone, Rapid, Easy to monitor patient
- Foreign bodies, air, hemorrhage
- Fractures
- Cost
- Needed for an MRI

/IRI

- Globe and intraocular injuries
- Orbital
- Foreign Bodies, hemorrhage
- Traumatic Cranial Neuropathies

Corneal Abrasion • FB sensation • Pain • Tearing • Photophobia

Corneal Abrasion: Treatment

- Cyclogyl 1% BID
- · Antibiotic qid
 - (Polytrim, Tobrex, Ocuflox)
- Pressure patch for large defects
- No patch:
 - contact lens, plant material
- Analgesic po or topical NSAID
- NOT ANESTHETICS

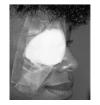

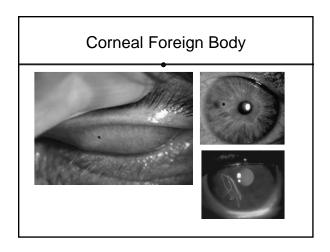

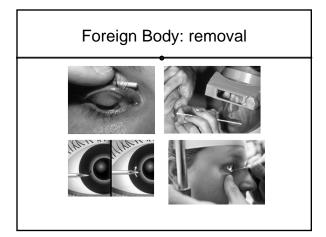

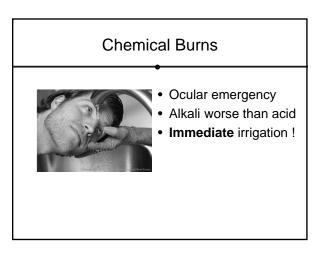

Chemical Keratopathy

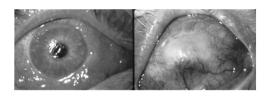

Chemical Burns:Initial ER Management

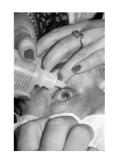

- · Topical anesthesia
- Copious irrigation
- Check the fornix
- Check for foreign bodies

Chemical Burns: treatment after irrigation

- Topical cycloplegic
- Topical antibiotic
- Patch eye
- Prompt referral to ophthalmologist

Blunt Closed Eye Injuries

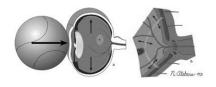

Hyphema

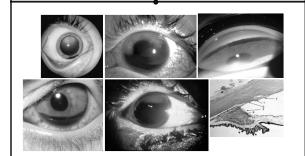

MANAGEMENT OF HYPHEMA

- Refer to an ophthalmologist
- Topical pred acetate 1%, and Atropine 1% BID
- Treat intraocular pressure if elevated
- No Aspirin
- · Head elevation, bed rest
- Daily followups for days 1-5.

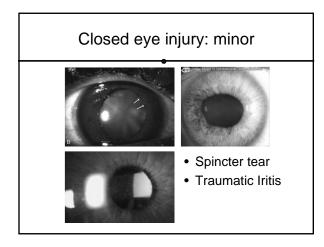

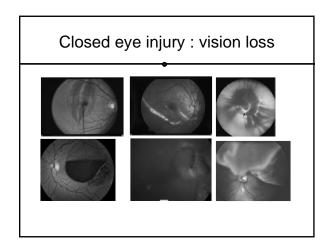





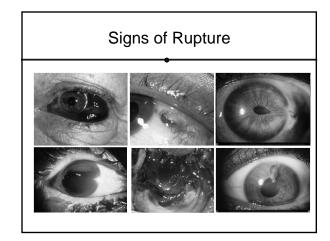

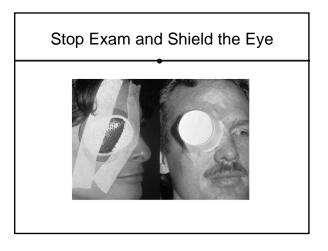

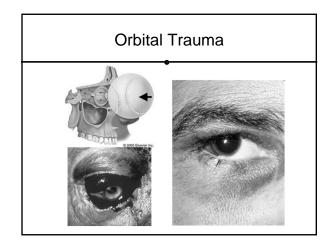

Blow out fracture: symptoms/signs

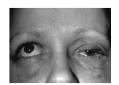

- Diplopia
- Restricted ductions
- Elevation, abduction.
- V2 hypesthesia
- Rim step
- Enophthalmos
- Crepitus of the eyelid

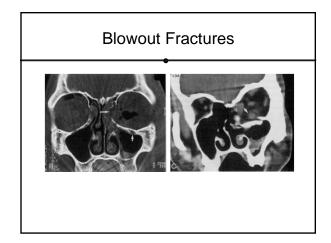

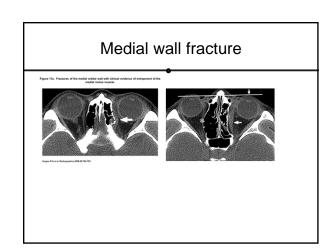

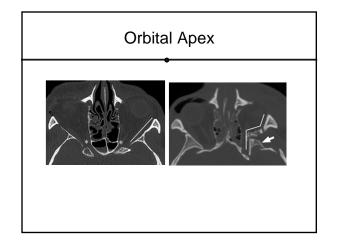

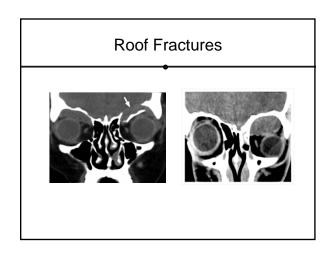

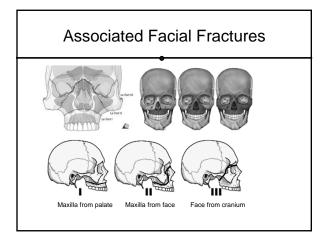

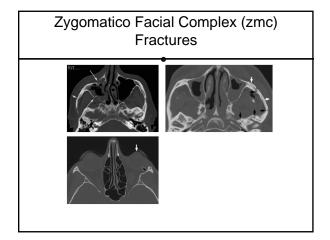

ORBITAL TRAUMA: BLOW-OUT FRACTURES

- Surgery indicated only for persistent diplopia or poor cosmesis
- Surgery can be delayed since diplopia may be transient

Lid lacerations

- Windshield-related or broken glass accidents
 - Consider foreign body and tissue loss.
- · Bite wounds
 - Consider infection (eg, rabies) and tissue loss.
 - In human bite wounds, determine the assailant's HIV and hepatitis status
- Caution with seemingly small penetrating lid lacerations,
 - underlying globe or intracranial trauma.
- Limited history in patients who are inebriated
- Children might conceal the details of their injury for fear of parental rebuke or implicating a playmate who caused the injury.
 - Be especially wary of underlying foreign bodies in children.
 - Consider spousal or parental abuse.

Anatomical Considerations

- Partial thickness, full thickness, location, adjacent structures
- Injury to the levator, medial canthal tendon, lateral canthal tendon, canaliculi, and supraorbital nerve.
- Orbital fat: violation of the septum and possible injury to the levator.
- Displacement /rounding of the canthal angles: canthal ligament injury.
- Medial lacerations: consider canalicular involvement.
- Superonasal lacerations : r/o intracranial penetration.
- Document: Diagram and Photograph the lid laceration, if appropriate.
- CT scan to rule out foreign body.

Lid lacerations

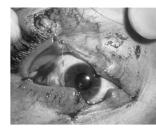

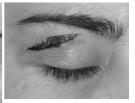

Full thickness

Superficial vs Deep

Canalicular Lacerations

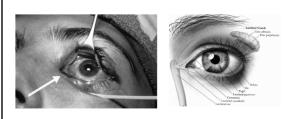

Deep lacerations with avulsion

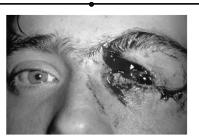

Superficial Lacerations

- Avoid lid margin retraction
- Give tetanus prophylaxis
- Remove superficial foreign bodies
- Rule out deeper foreign bodies

Small penetrating lacerations

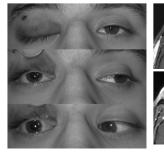





Intracranial penetration

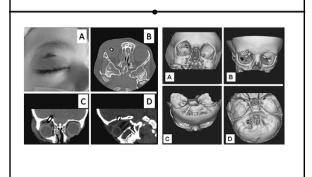

Foreign Bodies

CT scan

- Wood, vegetable: "air-like" hypodensity
- Glass: hyperdense
- Plastics: variable
- Metals: hyperdense with streak

MRI

· Better for wood and glass

Foreign Body

- · Identify material
- Organic: needs to come out
- · Non-organic: can be left in if asymptomatic and doesn't pose risk otherwise needs to be removed

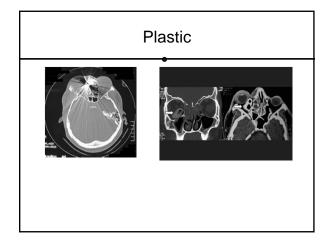

Orbital air v Pneumocephalus

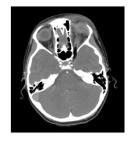

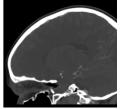

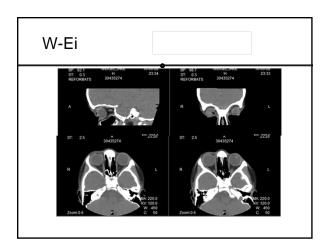

Emergency Eye Problems

Traumatic

Ocular or systemic disease

- Corneal abrasions
- Orbital fractures
- Lid, facial lacerations Red eye
- Hyphema
- Chemical injures
- Ruptured globes
- Foreign bodies
- · Orbito-cranial penetration.

- Sudden blindness
- Acute glaucoma
- · Orbital cellulitis

Urgency

- Chemical burns (minutes)
- Central retinal artery occlusion (1-6 h)
- Angle closure glaucoma (hours)
- Ruptured globe (<5-6 hours)
- Orbital cellulitis (admission, IV Ab)